



PRESENTING CLINICAL SIGNS

DATE History: Pre-anesthetic ECG showed a mild ventricular arrhythmia.

ECHOCARDIOGRAPHIC FINDINGS

7/21/22 2D, M-mode, and Doppler study.

PERFORMED BY: Left atrial size is normal. The mitral valve is normal. Left ventricular wall thickness is normal. Left ventricular internal dimensions are normal. Left ventricular systolic function is hyperdynamic. The aorta and aortic valve are normal. Right atrial and right ventricular dimensions are normal. The tricuspid valve is normal. The pulmonary artery and pulmonic valve are normal. No shunting lesions are visualized. No pericardial effusion or cardiac masses are seen.

Dr. Meredith Swart

INTERPRETED BY

Keith Blass, DVM,
MS, DACVIM
(Cardiology)

LA/Ao - 1.20
IVSd - 3.5 mm
LVPWd - 3.7 mm
LVIDd - 14.1 mm
LVIDs - 6.2 mm
FS - 56%
LVOT - 0.79 m/s
RVOT - 0.86 m/s

PATIENT

Pixyl Scheber

ASSESSMENT/RECOMMENDATIONS

Normal echocardiogram

SPECIES

Feline This examination demonstrates no evidence of structural heart disease. As such, no reason for the abnormality noted in Pixyl's ECG is appreciated in the image set.

BREED

Pixyl's cardiovascular risk for general anesthesia is low and there are no contraindications to the use of any anesthetic agents based on this exam, though it's possible that some precautions would be warranted depending on the type and severity of abnormality noted in her ECG.

DSH

No therapy is recommended based on this exam.

SEX

A recheck echocardiogram is recommended if new physical exam and/or clinical abnormalities suggestive of cardiac dysfunction develop.

FS

AGE

4 y

WEIGHT

6.8 lb

HOSPITAL NAME

Swart Veterinary
Imaging



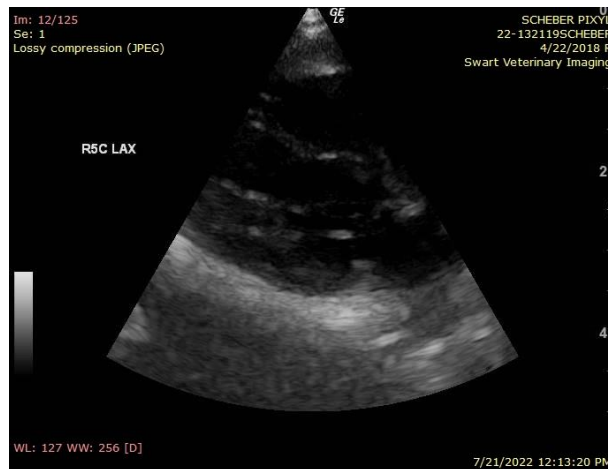

REFERRING VET The information and recommendations provided are based on the images presented by the

Dr. Swart



DATE referring veterinarian. No evaluation can be communicated regarding pathology that was not visible in the image/video clips provided.

7/21/22 Thank you for this referral. If the clinical or image interpretation does not parallel your findings or if I can be of any further assistance please contact me.

PERFORMED BY: Keith Blass, DVM, MS, DACVIM (Cardiology)
Dr. Meredith Swart KeithBlass@gmail.com
631-804-5754

INTERPRETED BY

Keith Blass, DVM,
MS, DACVIM
(Cardiology)

PATIENT

Pixyl Scheber

SPECIES

Feline

BREED

DSH

SEX

FS

AGE

4 y

WEIGHT

6.8 lb

HOSPITAL NAME

Swart Veterinary
Imaging

REFERRING VET

Dr. Swart